Presentation & imaging

- 34-year-old male violinist with 7-year history of known midbrain cavernoma, watched
- A year ago, had occasional headaches relieved by OTC analgesia
- Presented to ED with one-day history of severe headache, diplopia
- No nausea, vomiting or other neurological symptoms
- On examination – multi-directional diplopia, otherwise normal



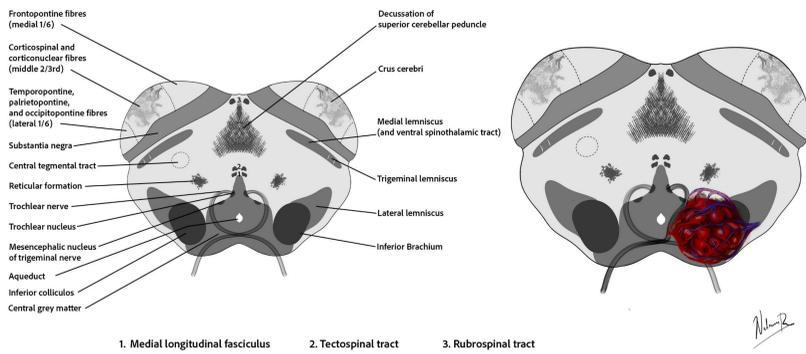

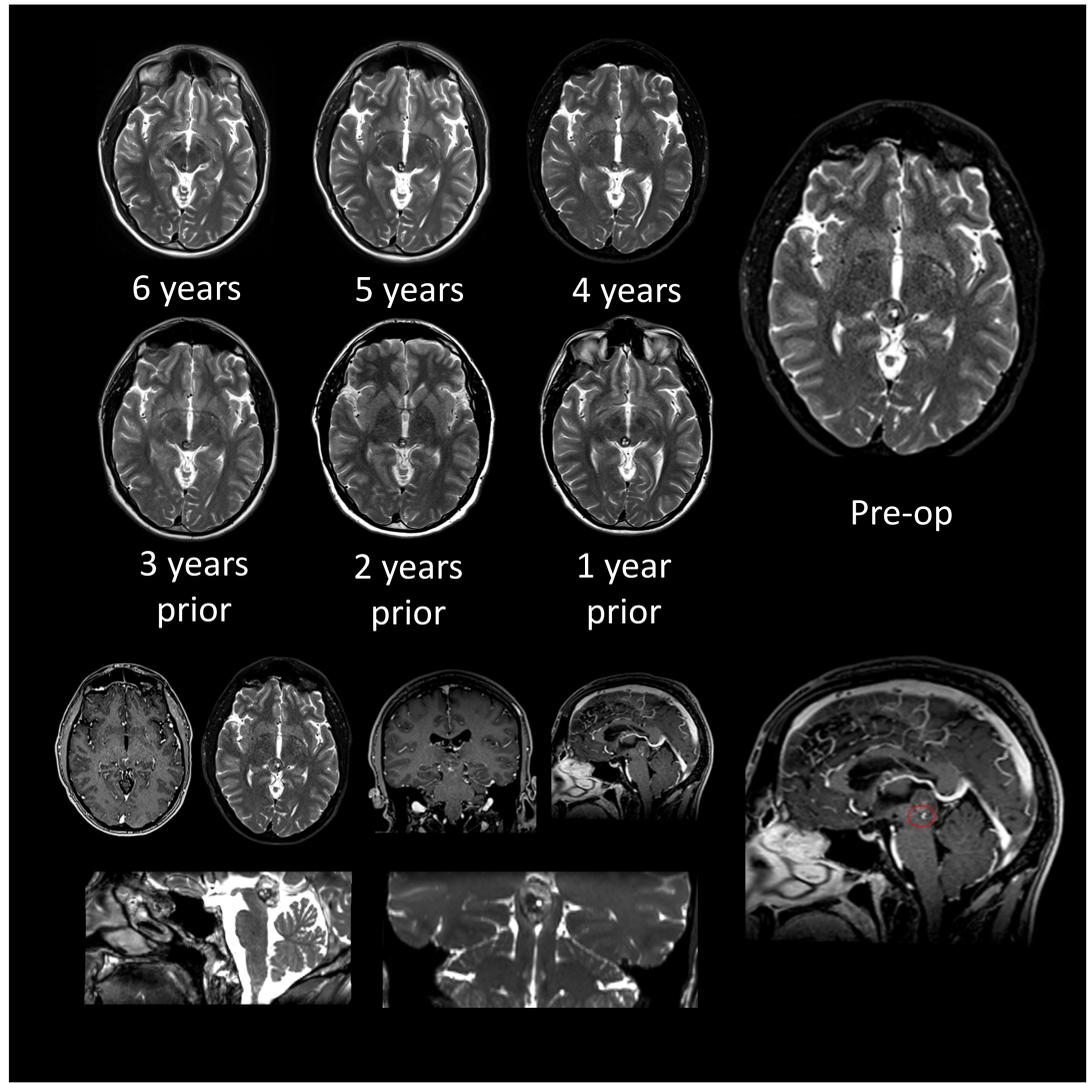

Procedure positioning, risks, alternatives and approach details



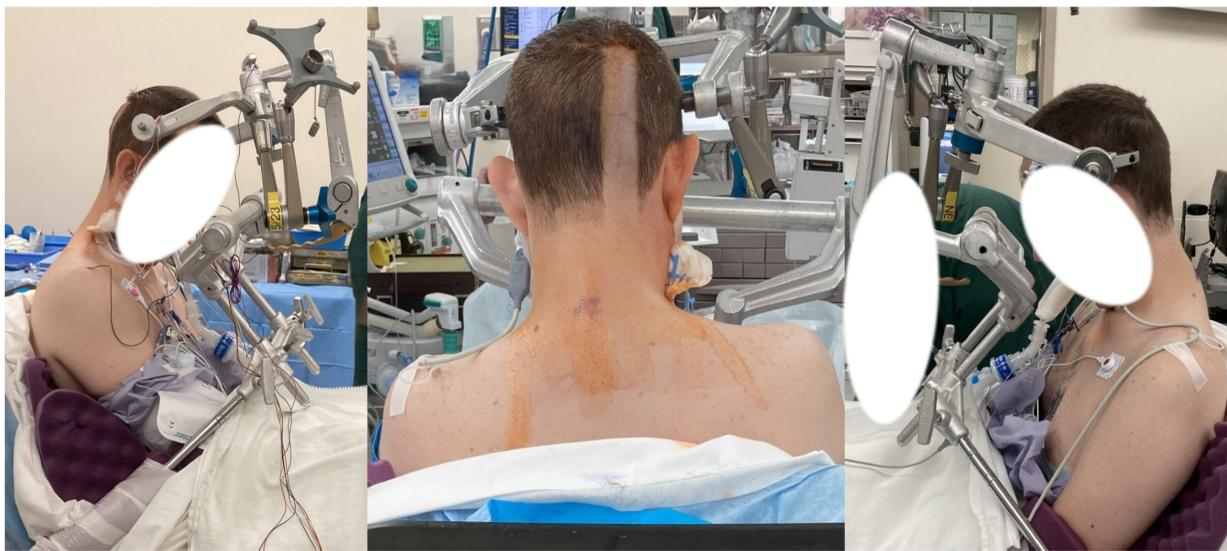

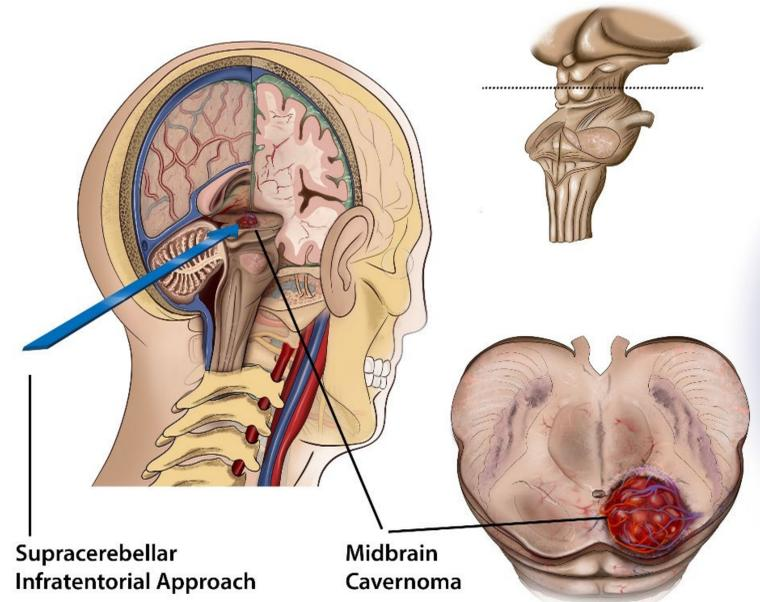

Clinical and imaging outcomes and Learning Points

- Discharged on POD2
- Diplopia resolved and remains neurologically intact on follow up

